



A



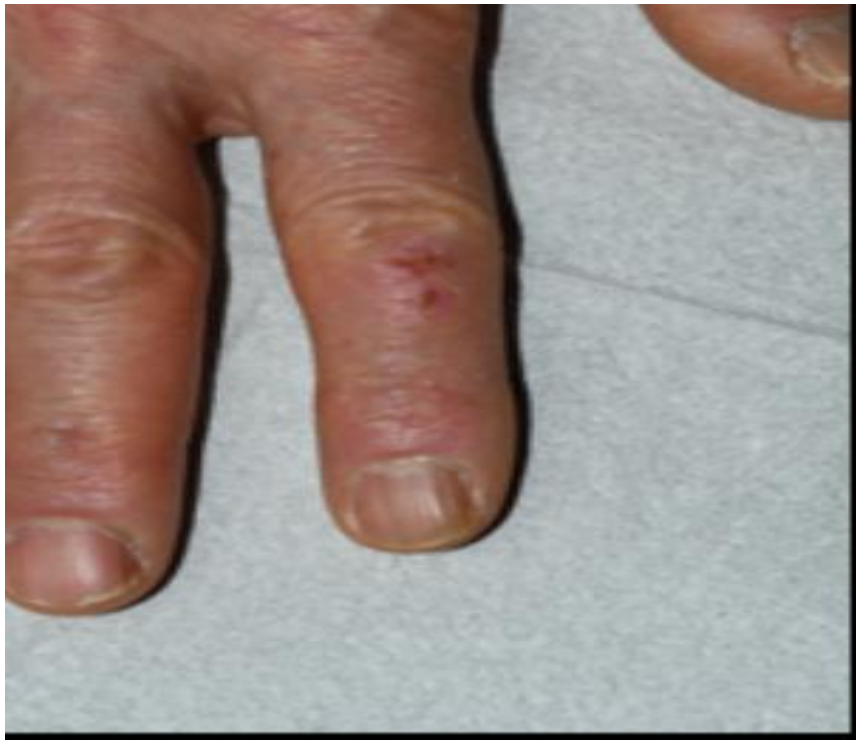

B

Supplementary Fig. 2. Right hand showing chronic radiation dermatitis lesion. (A) Overview of right hand. (B) Close-up of the right second finger, showing a protruding lesion accompanied by telangiectasia.